





927

NO FLEX

DRY INVESTIGATION FORM

Government of India

UNICAL BIOCHEMISTRY Unit & NEB, Biochemistry Lab

27/6/26

Arushi / 1F

K/C/O Juvenile Resp. Papillomatosis T B/L

Pneumothorax T B/L Pneumomediastinum T B/L

ICD in situ

11) 700
NPO 25 217R

Wt = 133/4.7

At = 19.2kg

Advice

Q/E

CC - sick

HR - 104/min

RR - 31/min

SpO₂ - 98% ↓

CRT < 3s

CP/FP +/+

Chest: B/L A/E ⊕

B/L crepts ⊕

ⓑ ICD in situ

ⓐ side ⓓ side

↑ chest wall movement

↑ chest wall movement

PIA: soft, NT

No OM

CNS: SIS₂ ⊕ Mo

CNS: 2/4/6

conscious oriented

Subcut ⊕
emphysema

- NPO/NL in situ / TT in situ

B/L ICD in situ / ⊕

- ~~Injectrixone 1g i.v~~
q 12hrly in 10mL NS (20mL)

~~add -~~ ~~try vancomycin 300mg in~~
30mL D5 over 1 hour
i.v q 6hrly (120mL)

~~try PCM 200mg i.v SOS~~

- Temp. charting

- ~~try Pentop 20mg i.v OD~~

- cold saline wash

- ~~IVF DNS + 1:100 KCL~~
@ 300mL i.v 6hrly

- strict I/O charting

- vital monitoring

Noted
by me

DR. AKSHAT JHINGAN
Senior Resident
Department of Paediatrics
VMMC & Safdarjung Hospital
New Delhi - 110029

25/6/26

Arushi | Female

26/6/26

Dx - 4yo Juvenile Resp. Papillomatosis ± B/L Pneumothorax ±
B/L Pneumomediastinum ± ICD in situ.

- Admitted ± Breathlessness x 9m.
low pitched voice

AIIMS Patna (28/1/25) → Broncho
Endoscopy - Juvenile onset Resp. papillomatosis

↓
Advised MIS guided excision ± open surgical Tracheostomy.
↓
lost to follow up.

↓
DDU - presentⁿ → ↑ RD x 1 day → Tracheostomy done
24/6/26 14/10 ↑ RD & stridor.

↓ fib
Development of B/L pneumothorax fib → ICD insertion.

HRCT → 4yo Pneumomediastinum? Tracheoesophageal injury

- Referred to Paeds medicine 14/10, Resp. papillomatosis

O/E

Vitals

HR - 90/min
RR - 32/min
SpO₂ - 96%
CRT - < 3sec
CP/PP - +/+
BP - 108/68 mmHg

S/E

Resp - B/L AE ⊕, AE ↓ on @ side.
crepts (diffuse crepts ⊕)
Retractions

CNS - G₁S₂ ⊕ Mo

ENS - conscious, oriented to TPP.
TT tube in situ

IA - soft | ~~no~~ tendu | No OM.
Rigidity | Guarding, ⊖

25/6/26

Adv:

wt - 19.2 kg.

- NPO till further orders / TT in situ / ICD^{B/L} in situ / TT care / ICD care
NG in situ
- (D2) - Inj ceftriaxone 950 mg in BD.
- Inj Pantop 20 mg in OD.
- wff DNS + 1:100 KCl @ 60 me/hr.
- Inj PCM 200 mg in QID.
- ICD output charting / NG aspirate charting.
- Frequent suctioning.
- wff vitals / RD.
- A/V LOS

Yunus
R3

Add

26
10 PM

25/6/26

ENT Notes

131B Paik Unit 1

non MLC

case of Juvenile papillomatosis &
pneumomediastinum.

Call sent 11/10 + tracheostomy care, dress
& mgmt of papillomatosis

01e - R. is conc. curled afebrile

Sp - 104/60 mmHg RR - 20 bpm SpO2 94%
No respiratory distress / stridor

4e - 5.5mm cuffed tracheostomy tube
↓
Suctioning done
↓
Good air leak

Tracheostomy dressing done ndv

- cont your line of mgmt of
in antibiotic & anal

- Daily tracheostomy dressing
- Reg tube suction & care
- Neb & NS 15b help
- chest physiotherapy
- SpO2 monitor
- A/w in ENT OPD R-44 8.30
for FOL dxles once to Sat
R. off O2 / inward 1280s.

Dr. MAMTA
PG Resident
Department of ENT
ENT Paik

25/6/26

Paeds Surgery call

25/6/26

000

ward 19

paeds Surgery

Respected Maam / Sir,

kindly examine the patient
 named Aushi / female / 11y 48 - Juvenile
 papillomatosis + pneumomediastinum +
 tracheostomised having resp distress.
 having crunching ~~at~~ feeling all over
 the abdomen. patient kept NPO. kindly
 recommend when to start feeds as well

Thanking you


  Dr. S. R. S. Paeds

S/R S. R. S. Paeds

w-21

- As documented multiple
 times in previous assessments,
 E/A - Soft; No signs of peritonitis
 - feed can be started if no
 contradiction from your side.


  Dr. S. R. S. Paeds

25/6/26

ENT call

25/6/26

DOD

ENT

ward 17

Respected Maam/Sir,

Kindly examine the patient
named Anushi / F / 11y Δ: Juvenile papilla-
matosis ~~are~~ tracheostomised + pneumomediastinum
~~to~~ I advised the patient regarding
tracheostomy care, dressing & management of
Juvenile papillomatosis.

Thanking You

Dr Piyas

Resident

Paediatrics

ward 21.

Dr. MAMTA
PG Resident
Department of ENT
New Delhi-110029

ENT notes on
Sep. sheet.

LEFT PINE SUPINE
1923



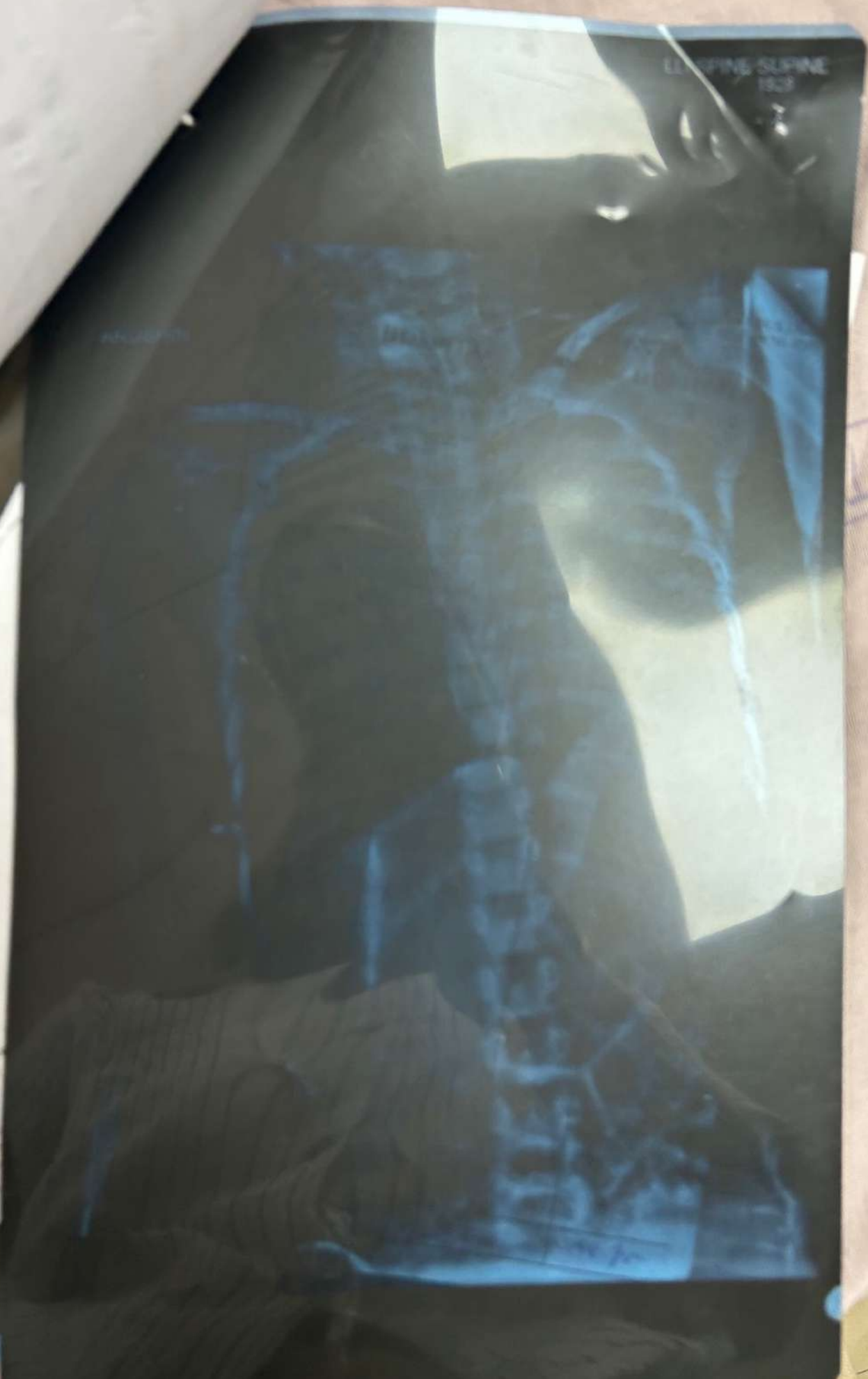

: SEPT

SUSHAKTI CHARITABLE TRUST

OUR RELIGION IS HUMANITY

PAN NO. ABBTS0498N

S. No.....77.....

Date.....30/6/24.....

श्रीमान,
शुभाक्ष चैरिबल ट्रस्ट
ऑफिस नं.-5, एस्ट शफायर
सेक्टर - 45, नोडा

महोदय,

मेरा नाम रबी देवी है और मैं वैजुशाय (बिहार) की
रहने वाली हूँ मैं बच्चे की नाम आरुषी है और वह केवल
पांच साल के हैं इसके अलावा लगे हैं बहुत तकलीफ
होती है और जब एलजा काका गया और
दोस्त हुए तो पता लगा की फेवरी में ट्यूमर
था। अजीबो तरह ने ऑपरेशन के लिए बोला
है लेकिन हमारे पास इतना पैसा नहीं है
की हम एलजा काका रकम उठाए और हमें
या एलजा नहीं हुआ तो मेरी बच्ची की
जान की जा सकती है तो कृपया कहे
हमारी मदद किजिए।
धन्यवाद

रबी देवी

SUSHAKTI CHARITABLE TRUST
REG. No. 38/2021
Office No. 5, EAST SHAPHIRE,
SADARPUR, SECTOR-45
NOIDA-201301 (U.P)